

DRIVER

004207" 56986960

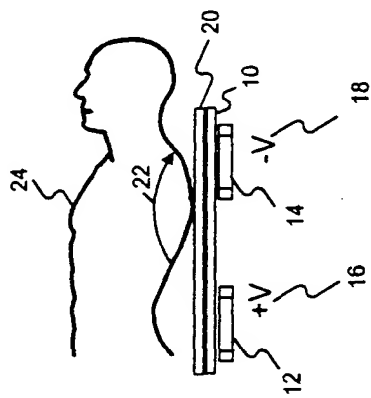

FIG. 2

[illegible]

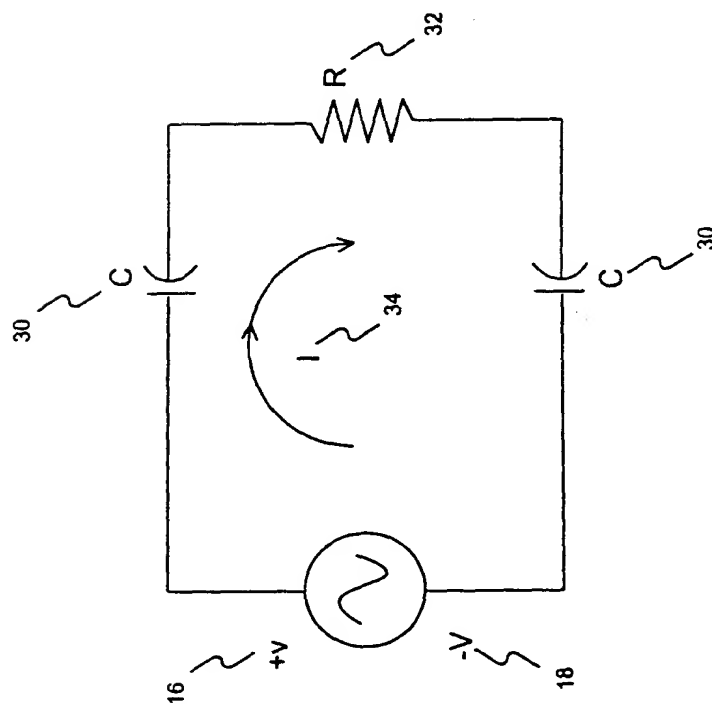

FIG. 3

| Case | Age | Sex | Duration | Site | Histology | Immunohistochemistry | Molecular biology | Outcome | Follow-up | Comments |
|------|-----|-----|----------|--------|----------------|----------------------|-------------------|---------|-----------|-------------------|
| | | | | | | | | | | |
| 1 | 65 | M | 10 years | Rectum | Adenocarcinoma | CK20, CD45 | HER2/neu | CR | 10 years | HER2/neu positive |
| 2 | 55 | F | 5 years | Colon | Adenocarcinoma | CK20, CD45 | HER2/neu | CR | 5 years | HER2/neu positive |
| 3 | 70 | M | 15 years | Rectum | Adenocarcinoma | CK20, CD45 | HER2/neu | CR | 15 years | HER2/neu positive |
| 4 | 60 | F | 8 years | Colon | Adenocarcinoma | CK20, CD45 | HER2/neu | CR | 8 years | HER2/neu positive |
| 5 | 68 | M | 12 years | Rectum | Adenocarcinoma | CK20, CD45 | HER2/neu | CR | 12 years | HER2/neu positive |
| 6 | 58 | F | 6 years | Colon | Adenocarcinoma | CK20, CD45 | HER2/neu | CR | 6 years | HER2/neu positive |
| 7 | 72 | M | 18 years | Rectum | Adenocarcinoma | CK20, CD45 | HER2/neu | CR | 18 years | HER2/neu positive |
| 8 | 62 | F | 9 years | Colon | Adenocarcinoma | CK20, CD45 | HER2/neu | CR | 9 years | HER2/neu positive |
| 9 | 75 | M | 20 years | Rectum | Adenocarcinoma | CK20, CD45 | HER2/neu | CR | 20 years | HER2/neu positive |
| 10 | 52 | F | 4 years | Colon | Adenocarcinoma | CK20, CD45 | HER2/neu | CR | 4 years | HER2/neu positive |

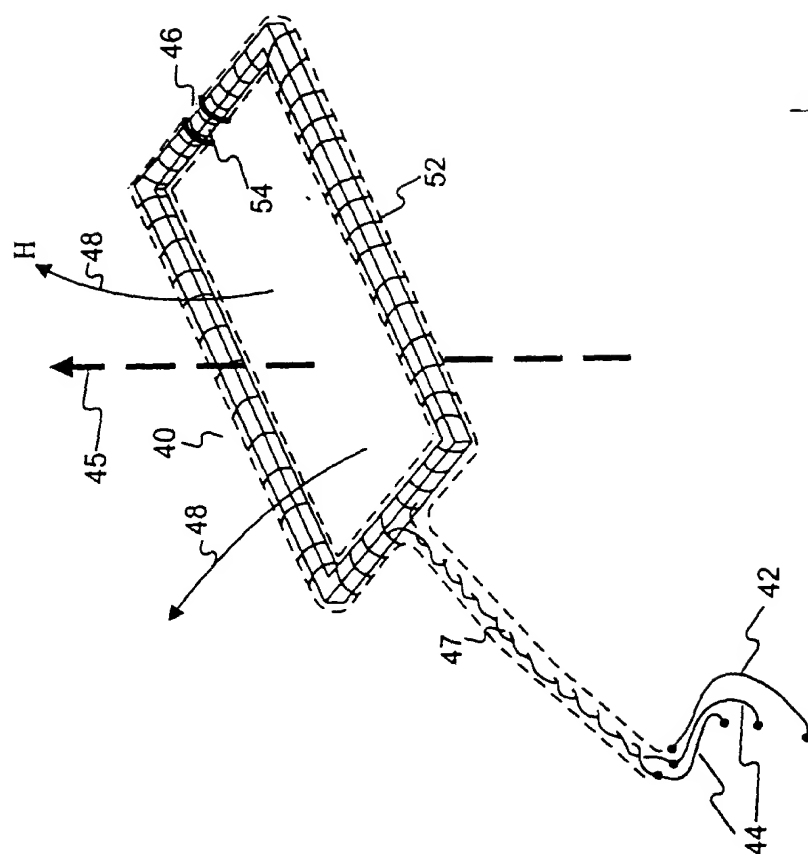

FIG. 4

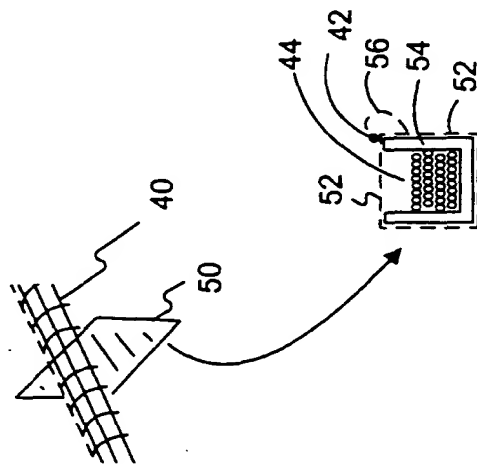

FIG. 5

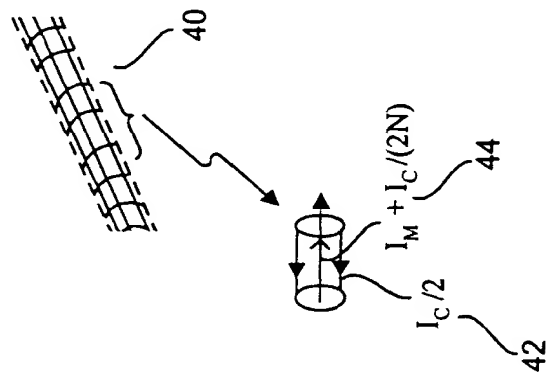

FIG. 6

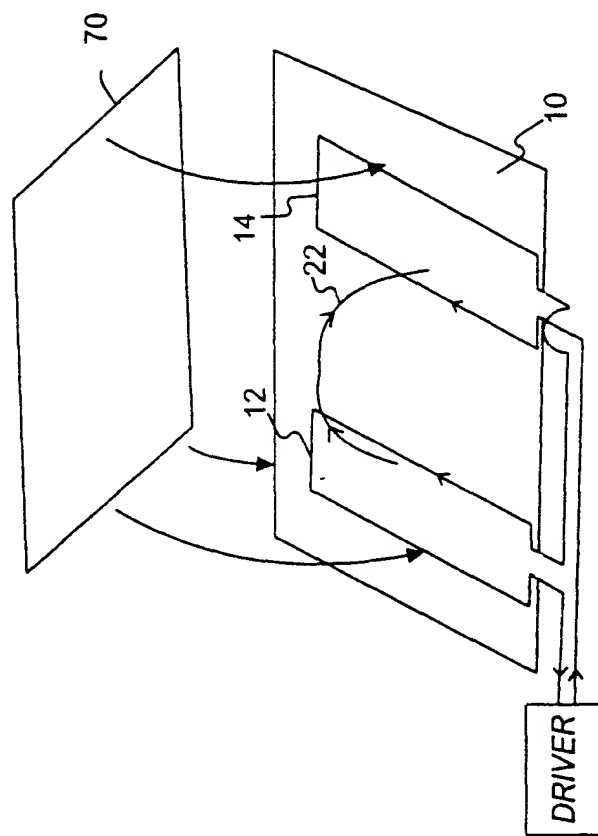

FIG. 7

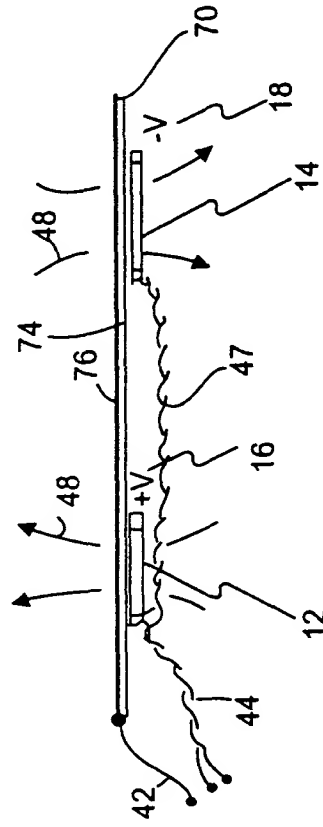

FIG. 8